

PULMONOLOGY

www.journalpulmonology.org



LETTER TO THE EDITOR

The "serial switcher" in severe asthma



Dear Editor,

Biologics represent an opportunity for severe, uncontrolled, T2-high asthmatic patients. Despite their careful prescription, response can be incomplete and a switch to another agent can be proposed.

A 69-year-old, never-smoker woman was admitted in 2009 to the Severe Asthma Unit with uncontrolled asthma symptoms. She was sensitized to dust mites and suffered from nasal polyps (NPs) relapsing 6 times after surgery. Daily maintenance treatment consisted of high ICS dose + long-acting beta-agonists and prednisone 5 mg. She also needed 6 bursts of OCS/year for asthma exacerbations (AEs). Pulmonary function was severely compromised (FEV₁ 0.69 L, FEV₁/ FVC 32%), and the other parameters showed F_ENO 18 ppb, Peripheral Blood Eosinophils (PBE) 1060 cells/ μ L, total IgE 198 UI/mL, ACT 11/25 and Sinonasal Outcome Test (SNOT-22) 58. She underwent fiberoptic bronchoscopy (protocol 1759/2008-14871/2009) and bronchial biopsies were collected (Fig. 1).

At cell count, eosinophils were 23.58 cells/mm² and neutrophils 108.49 cells/mm², both above the normality thresholds.¹ Other diagnoses were excluded. Asthma was classified as severe, late-onset, poorly controlled, frequently exacerbating with T2 phenotype² and mixed inflammatory profile.

Anti-IgE Omalizumab was prescribed and, after 8 years of treatment, ACT and SNOT-22 improved, PBE decreased as well as AEs (3/year), but FEV_1 unchanged. Daily ICS dose was reduced but still needing OCS. Therefore, Omalizumab was withdrawn due to an unsatisfying response.

In October 2017, after 3 months of washout, she started anti-IL5 Mepolizumab (1° switch) leading, after 3 years of treatment, to a good clinical and laboratory response with PBE falling to 130 cells/ μ L and further ICS dose reduction. Daily OCS was no longer needed and AEs were abolished. However, the patient still complained of bothering nasal symptoms due to recurrence of NPs. Mepolizumab was interrupted and, following 3 months of washout, anti-IL-4R α Dupilumab was prescribed (2° switch).

After just 3 weeks of therapy the patient showed great amelioration in terms of ACT and SNOT-22 score, FEV_1 and F_ENO values. As expected, PBE mildly increased. In March 2021, after 2 months, the patient complained of persistent

tachycardia and PBE raised to 2380 cells/ μ L. Based on these side effects, Dupilumab was interrupted.

After 4 months of a wash-out, asthma was uncontrolled and exacerbated, leading to starting anti-IL5R α Benralizumab (3° switch). After 6 months, clinical and functional parameters improved, AEs were abolished and PBE dropped to 0 cells/ μ L (Table 1). Facial RM showed a residual inflammatory tissue in osteomeatal complexes.

Different biologics can be prescribed in severe, uncontrolled, T2-high asthmatics. Based on surrogate biomarkers our patient showed a T2-high phenotype, while bronchial biopsies demonstrated a mixed inflammatory profile configuring a more severe disease.^{2,3} After prolonged Omalizumab treatment the patient could not suppress the risk of clinical worsening and couldn't interrupt OCS, leading to the switch to Mepolizumab. Currently, there are no clear recommendations neither for switching from one biologic therapy to another nor about the length of the washout period between drugs.⁴ Patients who failed Omalizumab treatment resulted in Real-life experiences to be good candidates for a successful anti-IL5 therapy.⁵

Mepolizumab seemed to be the correct treatment for our patient. However, recurrence of NPs, a well-known risk factor for poor asthma control and a cause of poor response to anti-IL-5 treatments, may cause physicians to switch between biologics.⁴ Dupilumab, effective on both severe asthma and NPs,⁶ was started leading to clinical improvement after only 3 weeks. Unfortunately, it was cautiously withdrawn after side effects occurred. Even if clinically mild, side effects significantly impact the quality of life, for

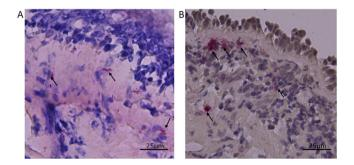

Fig. 1 Representative photomicrographs showing cells staining positively for the eosinophilic cationic protein (eosinophils, panel A) and neutrophil elastase (neutrophils, panel B) ($40 \times$ magnification). Arrows indicate positively stained cells.

https://doi.org/10.1016/j.pulmoe.2022.12.004

2531-0437/© 2023 Sociedade Portuguesa de Pneumologia. Published by Elsevier España, S.L.U. This is an open access article under the CC BY-NC-ND license (http://creativecommons.org/licenses/by-nc-nd/4.0/).

| | Before Omalizumab (2009) | After 8 Years of Omalizumab (2017) | After 3 Years of Mepolizumab (Oct 2020) | After 3 Weeks of Dupilumab (2021) | After 6 Months of Benralizumab (2021) |
|--|--------------------------------|--|---|--|---|
| ACT score | 11/25 | 20/25 | 22/25 | 23/25 | 25/25 |
| SNOT-22 score | 58 | 36 | 26 | 4 | 6 |
| FEV ₁ (L) | 0.69 | 0.67 | 0.81 | 1.24 | 1.10 |
| FEV₁ (% pred.) | 36 | 45 | 50 | 70 | 81 |
| FVC (L) | 2.18 | 1.97 | 2.10 | 2.71 | 2.29 |
| FVC (% pred.) | 95 | 106 | 131 | 117 | 134 |
| FEV ₁ /FVC ratio (%) | 32 | 31 | 29 | 45.7 | 42 |
| FEV1/FVC ratio (% pred.) | - | 37 | 38 | 59 | 51 |
| F _E NO (ppb) | 18 | - | 42 | 28 | 58 |
| PBE (cells/ μ L) | 1060 | 630 | 130 | 1020 | 0 |
| PBE (%) | 12.6 | 7.7 | 1.9 | 14 | 0 |
| Asthma exacerbations previous year (n) | 6 | 3 | 0 | Asthma exac- erbations from the start of Dupilumab: 0 | Asthma excer- bations from the start of Benralizumab: 0 |
| Inhaled maintenance treatment (Budeso- nide/mcg/day) | 1800 | 1200 | 800 | 800 | 800 |
| Oral corticosteroid (Prednisone/mg/day) | 5 | 2.5 | - | - | - |

 Table 1
 Table showing the improvement over time in functional pulmonary parameters, clinical scores, decrease in asthma exacerbations (OCS bursts previous year) and maintenance treatment, switching from one biologic to another.

ACT= Asthma control test, FEV_1 = Forced expiratory volume in the first second, FVC= forced vital capacity, FEV_1 /FVC ratio=Tiffeneau Index, F_ENO =Fractional exhaled nitric oxide, PBE=Peripheral blood eosinophils, SNOT-22=Sinonasal outcome test, % pred.= % predicted.

example tachycardia in an old lady already symptomatic for asthma. A mild to moderate increase in PBE is expected but usually transient following Dupilumab. However, high and sustained PBE suggests close monitoring and investigation of eosinophilic-related morbidity.⁷

Finally, Benralizumab caused complete control of nasal and asthmatic symptoms with evidence of mild inflammatory sinonasal tissue reduction.

This clinical case shows that the appropriate biologic should be selected according to the dominant severe asthma phenotype. Surrogate biomarkers are currently used for disease phenotyping, however, overlap between T2 endotypes is often evident, complicating the choice for the best treatment. In some specific cases, performing bronchial biopsy gives a more detailed profile of the underlying inflammatory pathway. Today the identification of treatable traits, more susceptible to a certain biologic, may guide the choice. The lack of biomarkers predictors of clinical response may justify the failure and a switch of treatment. An algorithm for appropriate switching has been proposed but its application in real life needs further observation.⁸

We evaluated 4 different biologics in the same patient, improving step-by-step from one biologic agent to another (Table 1). At the age of 82, she feels much better than when she was 69: FEV_1 , ACT and SNOT improved over time such as the burden of daily treatment.

Conflicts of interest

The authors have no conflicts of interest to declare.

Acknowledgements

We thank Miss. Laura Gibson for the English language revision. We thank Dr. Vitina Carriero and Dr. Francesca Bertolini for their kind contribution.

This clinical case was selected for "Lungs on Fire: airway diseases" (session 421) at the ERS Virtual International Congress 2021, 5-8 September.

Supplementary materials

Supplementary material associated with this article can be found in the online version at doi:10.1016/j.pul moe.2022.12.004.

References

- Ricciardolo FLM, Sorbello V, Gallo F, Massaglia GM, Favatà G, Conticello S, et al. Identification of IL-17F/frequent exacerbator endotype in asthma. J Allergy Clin Immunol. 2017;140:395–406. https://doi.org/10.1016/j.jaci.2016.10.034.
- 2. Ricciardolo FLM, Sprio AE, Baroso A, Gallo F, Riccardi E, Bertolini F, et al. Characterization of T2-low and T2-high asthma

phenotypes in real-life. Biomedicines. 2021;9(11):1684. https://doi.org/10.3390/biomedicines9111684.

- Moore WC, Hastie AT, Li X, Li H, Busse WW, Jarjour NN, et al. Sputum neutrophil counts are associated with more severe asthma phenotypes using cluster analysis. J Allergy Clin Immunol. 2014;133:1557–63.e5. https://doi.org/10.1016/j.jaci.2013.10.011.
- Eger K, Kroes JA, Ten Brinke A, Bel EH. Long-term therapy response to anti-il-5 biologics in severe Asthma-A real-life evaluation. J Allergy Clin Immunol Pract. 2021;9:1194–200. https:// doi.org/10.1016/j.jaip.2020.10.010.
- Carpagnano GE, Pelaia C, D'Amato M, Crimi N, Scichilone N, Scioscia G, et al. Switching from omalizumab to mepolizumab: reallife experience from Southern Italy. Ther Adv Respir Dis. 2020;14:1753466620929231. https://doi.org/10.1177/17534666 20929231.
- Laidlaw TM, Bachert C, Amin N, Desrosiers M, Hellings PW, Mullol J, et al. Dupilumab improves upper and lower airway disease control in chronic rhinosinusitis with nasal polyps and asthma. Ann Allergy Asthma Immunol. 2021;126:584–92.e1. https://doi. org/10.1016/j.anai.2021.01.012.
- Caminati M, Olivieri B, Dama A, Micheletto C, Paggiaro P, Pinter P, et al. Dupilumab-induced hypereosinophilia: review of the literature and algorithm proposal for clinical management. Expert Rev Respir Med. 2022;16:713–21. https://doi.org/10.1080/ 17476348.2022.2090342.

 Papaioannou AI, Fouka E, Papakosta D, Papiris S, Loukides S. Switching between biologics in severe asthma patients. When the first choice is not proven to be the best. Clin Exp Allergy. 2021;51:221-7. https://doi.org/10.1111/cea.13809.

E. Riccardi^a, G. Guida^{a,b}, S. Pizzimenti^b, F.L.M. Ricciardolo^{a,b,c,*}

^a Department of Clinical and Biological Sciences, University of Turin, Italy

^b Severe Asthma and Rare Lung Disease Unit, San Luigi Gonzaga University Hospital, Orbassano, Turin, Italy ^c Institute of Translational Pharmacology, National Research Council (IFT-CNR), section of Palermo, Italy

^{*} Corresponding author at: Department of Clinical and Biological Sciences, University of Turin, Head of Severe Asthma and Rare Lung Disease Unit, San Luigi Gonzaga University Hospital, Regione Gonzole 10, 10043 Orbassano, Turin, Italy.

E-mail address: fabioluigimassimo.ricciardolo@unito.it (F.L. Ricciardolo).

Received 17 October 2022; Accepted 5 December 2022 Available online 28 January 2023