

Despite DP, she remained asymptomatic, with good tolerance to nivolumab and letrozole. Immunotherapy proceeded until present (thirty-nine months), given the clinical benefit (Fig. 1).

In synchronous tumours, the most advanced assumes a prognostic importance. Although lung and breast tumours are common in females, their synchronous diagnosis is infrequent.<sup>2</sup> The patient's tumours didn't present a common mutational background.

Molecular classification of NSCLC has a direct impact on prognosis and treatment choices. *STK11* is thought to have a role on pulmonary tumorigenesis, often associated with *KRAS*.<sup>3,4</sup> The reported *STK11* pS69\* mutation results in a premature stop codon within its kinase domain, associated to more aggressive tumours, shorter progression-free survival and overall survival.<sup>1,3</sup> Additionally, this mutation has been associated with significantly shorter time on PD-1/PD-L1 blockade therapy in NSCLC (or even resistance),<sup>3</sup> possibly by reducing density of tumour infiltrating cytotoxic CD8+T lymphocytes.<sup>5</sup> Despite the *STK11* mutation, our patient presented a long survival and a clinical benefit from immunotherapy, as well as from thoracic radiotherapy and its possible abscopal effect.

## Funding

This research did not receive any specific grant from funding agencies in the public, commercial, or not-for-profit sectors

## Conflicts of interest

The authors have no conflicts of interest to declare.

## References

1. Pécuchet N, Laurent-Puig P, Mansuet-Lupo A, Legras A, Alifano M, Pallier K, et al. Different prognostic impact of *STK11* mutations in non-squamous non-small-cell lung cancer. *Oncotarget*. 2017;8:23831–40.
  2. Vogt A, Schmid S, Heinemann K, Frick H, Herrmann C, Cerny T, et al. Multiple primary tumours: challenges and approaches, a review. *ESMO Open*. 2017;2:e000172.
  3. Skoulidis F, Goldberg ME, Greenawalt DM, Hellmann MD, Awad MM, Gainor JF, et al. *STK11/LKB1* mutations and PD-1 inhibitor resistance in *KRAS*-mutant lung adenocarcinoma. *Cancer Discov*. 2018;8:822–35.
  4. Ji H, Ramsey MR, Hayes DN, Fan C, McNamara K, Kozlowski P, et al. *LKB1* modulates lung cancer differentiation and metastasis. *Nature*. 2007;448:807–10.
  5. Koyama S, Akbay EA, Li YY, Aref AR, Skoulidis F, Herter-Sprie GS, et al. *STK11/LKB1* deficiency promotes neutrophil recruitment and proinflammatory cytokine production to suppress T-cell activity in the lung tumor microenvironment. *Cancer Res*. 2016;76:999–1008.
- I. Domingues<sup>a,\*</sup>, S. Cedres<sup>b</sup>, A. Callejo<sup>b</sup>, A. Vivancos<sup>c</sup>, A. Martinez-Marti<sup>b</sup>, E. Felip<sup>b</sup>
- <sup>a</sup> Medical Oncology Department, Portuguese Institute of Oncology of Coimbra, Coimbra, Portugal  
<sup>b</sup> Medical Oncology Department, Vall d'Hebron University Hospital and Vall d'Hebron Institute of Oncology (VHIO), Barcelona, Spain  
<sup>c</sup> Cancer Genomics Group, Vall d'Hebron Institute of Oncology (VHIO), Barcelona, Spain
- \* Corresponding author.  
 E-mail address: [isabelcpdomingues@gmail.com](mailto:isabelcpdomingues@gmail.com) (I. Domingues).  
 Available online 7 August 2019  
<sup>1</sup> Permanent address.

<https://doi.org/10.1016/j.pulmoe.2019.05.002>  
 2531-0437/

© 2019 Sociedade Portuguesa de Pneumologia. Published by Elsevier España, S.L.U. This is an open access article under the CC BY-NC-ND license (<http://creativecommons.org/licenses/by-nc-nd/4.0/>).

## Mutational profile of non-small cell lung cancer patients: Use of next-generation sequencing



Lung cancer has the highest incidence and mortality worldwide.<sup>1</sup> Nowadays target therapy is the first line therapy in metastatic non-small cell lung cancer (NSCLC) in patients with target mutations.<sup>2,3</sup> Next-generation sequencing (NGS) permits simultaneous reading of DNA sequences, with deep sequencing, allowing for the detection of genetic variants that occur at low percentages,<sup>4</sup> in a short period of time and with relatively low cost.<sup>5</sup>

The aim of this study was to evaluate the mutational profile in patients with NSCLC, diagnosed in a Tertiary Hospital, which performed molecular testing by NGS.

We carried out a retrospective review of 204 patients with NSCLC who performed NGS in the Thoracic Tumors

Multidisciplinary Unit of Vila Nova de Gaia-Espinho Hospital Center between April 2016 and May 2018. We included in our study only patients with at least one mutation identified by NGS. Sociodemographic and clinical data were retrospectively reviewed from clinical files. Descriptive statistics were used to analyze patient's characteristics.

Our NGS technique include the "Oncomine Solid Tumor DNA" and the "Oncomine Solid Tumor Fusion Transcript" panels that allow for the identification of variants in the genes *EGFR*, *KRAS*, *NRAS*, *BRAF*, *MET*, *ERBB4* (*HER4*), *ERBB2* (*HER2*), *ALK*, *PI3KCA* and *PTEN* and gene rearrangements in *ALK*, *ROS1* and *RET*. This NGS technique, developed and validated by IPATIMUP Diagnostics, allowed us, with a sensibility >99%, to detect nucleotide substitutions with allelic fraction >5% and rearrangements in 1% of the RNA, in samples with more than 20% of neoplastic cells.

As a result, of the 204 patients with NSCLC who performed NGS 121 (59%) had some mutation and therefore



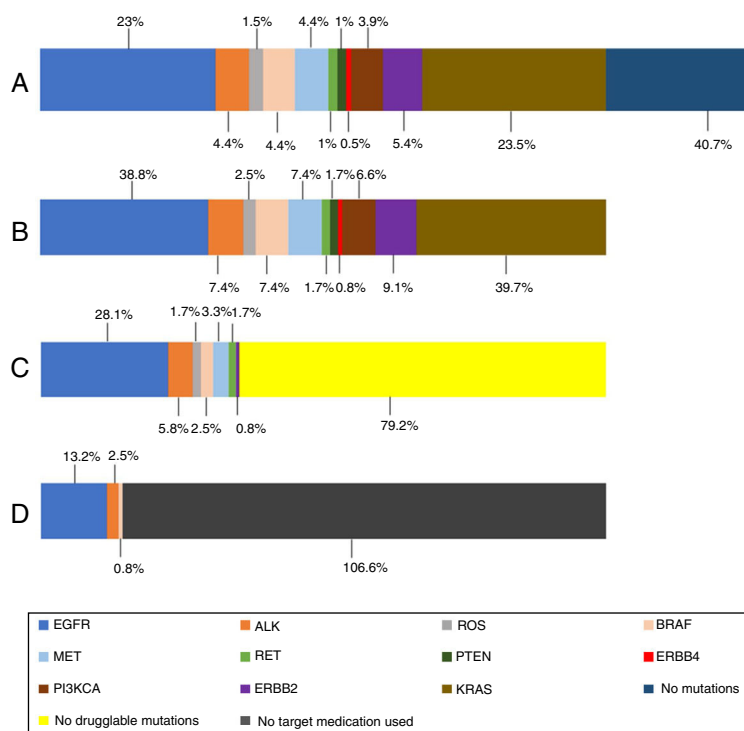

**Figure 1** (A) Prevalence of mutations in all NGS patients; (B) prevalence of mutations in NGS positive patients; (C) prevalence of druggable mutations in NGS positive patients (off-label regimen in case of MET, RET and ERBB2 mutations); (D) prevalence of treated mutations in NGS positive patients. KRAS ( $n=48$ ); EGFR ( $n=47$ ); ERBB2 ( $n=11$ ); MET ( $n=9$ ); BRAF ( $n=9$ ); ALK ( $n=9$ ); PI3KCA ( $n=8$ ); ROS ( $n=3$ ); RET ( $n=2$ ); PTEN ( $n=2$ ); ERBB4 ( $n=1$ ).

were included. Patients were mostly male ( $n=71$ ; 58.7%), with a mean age of  $66 \pm 10$  years-old. Most patients were smokers ( $n=36$ ; 30%) or former smokers ( $n=44$ ; 36%) and had a performance status  $<2$  ( $n=103$ ; 85%). NGS was performed prior to any line of treatment in 109 patients (90%). For the remaining 10% of patients ( $n=12$ ) NGS was performed in the course of the disease, after one or more lines of treatment.

Adenocarcinoma was the most frequent histological type ( $n=110$ ; 90.9%). Others histological types were: squamous cell carcinoma ( $n=5$ ; 4.1%), NSCLC not otherwise specified ( $n=5$ ; 4.1%) and large cell neuroendocrine lung carcinoma ( $n=1$ ; 0.8%).

According to TNM Staging, most patients were in stage IVB ( $n=34$ ; 28.1%) or stage IVA ( $n=33$ ; 27.3%) when NGS was performed.

In the 121 patients, 149 mutations were identified (Fig. 1). The genes more frequently mutated were KRAS ( $n=48$ ) and EGFR ( $n=47$ ). Overall prevalence of each mutation in patients who performed NGS are also presented in Fig. 1.

More than one mutation was identified in 21 patients (17.3%): 4 patients had 3 concomitant mutations and 2 patients had 4 concomitant mutations (Table 1). Of those patients, just one single case was treated with target therapy, after analysis of the mutational profile and the allelic frequencies of each mutation. For this case, the tyrosine

kinase inhibitor was chosen based on the two mutations with higher allelic frequencies.

Target therapy, as first line treatment, was started in 30% of stage IV patients ( $n=20$ ): erlotinib ( $n=8$ ), gefitinib ( $n=3$ ), afatinib ( $n=3$ ), crizotinib ( $n=2$ ), erlotinib + bevacizumab ( $n=2$ ), alectinib ( $n=1$ ) and dabrafenib + trametinib ( $n=1$ ).

Target therapy has become the first line of treatment in patients with metastatic NSCLC with target mutations. Until a few years ago, single gene analysis methods were the main option for performing mutational profile analysis. However, this technique is time consuming and requires a large amount of tumor DNA, which may not be available. NGS has become an alternative because it enables a simultaneous multiple gene analysis, using less DNA and is a quick and cost-effective technique. In the present study, 59% of patients that performed NGS presented a molecular variant in the genes of our NGS panel which made allowed us to start first line target therapy in 30% of stage IV patients.

In our study, many tumors had more than one mutation, with 6 patients having more than 3 concomitant mutations, which is rarely described in the literature. More than one patient had 2 or 3 mutations identified in the same gene and there were patients with more than one mutation suitable for target therapy. This was detected because sensitivity obtained by NGS is superior to the previ-

**Table 1** Concomitant mutations and treatment decision.

Concomitant mutations	Stage	Treatment decision
KRAS (exon 2; AF 59%) + EGFR (exon 21; AF 3%)	IVA	Chemotherapy
KRAS (exon 2; AF 18%) + ERBB2 (exon 21; AF 4%)	IA	Surgery
KRAS (exon 2; AF 57%) + ALK (exon 11; AF 43%)	IVB	Best supportive care
KRAS (exon 2; AF 43%) + MET (exon 14 skipping)	IVB	Immunotherapy
KRAS (exon 2; AF 15%) + MET (exon 16; AF 7%)	IB	Surgery
KRAS (exon 2; AF 30%) + MET (exon 2; AF 35%)	IVB	Chemotherapy
KRAS (exon 2; AF 33%) + PI3KCA (exon 10; AF 15%)	IVA	Chemotherapy
KRAS (exon 2; AF 42%) + PI3KCA (exon 14; AF 3%)	IVB	Death before decision
KRAS (exon 2; AF 8%) + BRAF (exon 11; AF 6%)	IVA	Best supportive care
EGFR (exon 19; AF 8%) + MET (exon 14; AF not available)	IVB	Death before decision
EGFR (exon 21; AF 11%) + ERBB2 (exon 21; AF 19%)	IA	Surgery
EGFR (exon 19; AF 14%) + EGFR (exon 21; AF 12%)	IIIA	Surgery
EGFR (exon 21; AF 28%) + PI3KCA (exon 6; AF 26%)	IIA	Neoadjuvant chemotherapy + surgery
ERBB2 (exon 21; AF 6%) + ERBB2 (exon 21; AF 9%)	IVA	Chemotherapy
ALK (rearrangement) + MET (exon 14; AF not available)	IB	Stereotactic radiotherapy
MET (exon 2; AF 44%) + ERBB2 (exon 20; AF 9%) + PI3KCA (exon 10; AF 21%)	IVA	Chemotherapy
KRAS (exon 3; AF 30%) + ERBB2 (exon 20; AF 4%) + ERBB2 (exon 21; AF 7%)	IVB	Chemotherapy
EGFR (exon 21; AF 20%) + EGFR (exon 20; AF 5%) + ROS (rearrangement)	IA	Stereotactic radiotherapy
EGFR (exon 19; AF 47%) + EGFR (exon 20; AF 6%) + EGFR (exon 21; AF 67%)	IVA	Erlotinib
KRAS (exon 2; AF 23%) + EGFR (exon 21; AF 8%) + ERBB4 (exon 15; AF 4%) + MET (exon 2; AF 7%)	IVA	Chemotherapy
KRAS (exon 4; AF 6%) + EGFR (exon 20; AF 3%) + MET (exon 19; AF 4%) + PTEN (exon 8; AF 22%)	IVB	Best supportive care

AF: allelic frequency.

ous molecular techniques, making possible the detection of genetic variants that occur at low percentages. This mutational profile with concomitant mutations probably reflects tumor heterogeneity and can help us to personalize the therapeutics but, at same time, makes the therapeutics decisions more difficult in patients with more than one mutation.

Our study is the first presentation of NGS data in Portugal. Since is a retrospective single center study, the sample is relatively small. It might be interesting to create a multi-center database to provide a registration of the Portuguese NSCLC mutational profile.

In conclusion, the use of NGS has been increasing and has allowed us to evaluate more accurately the mutational profile of the tumors and detect genetic variants that occur at low percentages. This allows for the use of already approved target therapy or the integration of patients into clinical trials. On the other hand, the detection of concomitant mutations makes the therapeutic decisions in patients with NSCLC even more complex and challenging.

## Funding

This research did not receive any specific grant from funding agencies in the public, commercial, or not-for-profit sectors.

## Conflicts of interest

None to declare.

## References

1. Cancer Today Website, World Health Organization, site: <http://gco.iarc.fr/today/home> [visited in 17.12.18].
2. Planchard D, Popat S, Kerr K, Novello S, Smit EF, Faivre-Finn C, et al., ESMO Guidelines Committee. Metastatic non-small cell lung cancer: ESMO Clinical Practice Guidelines for diagnosis, treatment and follow-up. *Ann Oncol.* 2018;29 Suppl. 4:iv192–237, <http://dx.doi.org/10.1093/annonc/mdy275>.
3. Guidelines NCCN.

4. Coco S, Truini A, Vanni I, Dal Bello MG, Alama A, Rijavec E, et al. Next generation sequencing in non-small cell lung cancer: new avenues toward the personalized medicine. *Curr Drug Targets*. 2015;16:47–59.
5. Hinrichs JWW, Marja van Blokland WT, Moons MJ, Radersma RD, Radersma-van Loon JH, de Voijis CMA, et al. Comparison of next-generation sequencing and mutation-specific platforms in clinical practice. *Am J Clin Pathol*. 2015;143:573–8, <http://dx.doi.org/10.1309/AJCP40XETVYAMJPY>.

D. Reis<sup>a,\*</sup>, C. Marques<sup>a</sup>, M. Dias<sup>b</sup>, S. Campaignha<sup>b</sup>, L. Cirnes<sup>c</sup>, A. Barroso<sup>b</sup>

<sup>a</sup> *Pulmonology Department, Vila Nova de Gaia-Espinho Hospital Center, Conceição Fernandes Street, 1079 Vila Nova de Gaia, Portugal*

<sup>b</sup> *Thoracic Tumors Multidisciplinary Unit, Pulmonology Department, Vila Nova de Gaia-Espinho Hospital Center, Conceição Fernandes Street, 1079 Vila Nova de Gaia, Portugal*

<sup>c</sup> *Institute of Molecular Pathology and Immunology of the University of Porto (IPATIMUP), Portugal*

\*Corresponding author.

E-mail address: [daniel.reis91@hotmail.com](mailto:daniel.reis91@hotmail.com) (D. Reis).

<https://doi.org/10.1016/j.pulmoe.2019.05.003>  
2531-0437/

© 2019 Sociedade Portuguesa de Pneumologia. Published by Elsevier España, S.L.U. This is an open access article under the CC BY-NC-ND license (<http://creativecommons.org/licenses/by-nc-nd/4.0/>).

## Long-life relationships always bring trouble



A 58-year-old woman, a butcher from her youth and a history of hemoptysis related to respiratory infection at the age of 30, was admitted into Intensive Care Unit for life-threatening hemoptysis and respiratory hypoxemic insufficiency. The bronchoscopy identified bleeding coming from the lower right lobe with an incipient clot. Computerized thoracic tomography revealed ground glass opacities in the middle and lower right lobes, probably indicative of blood filling alveoli. She was extubated 24h later and continued on antitussive treatment and amoxicillin/clavulanic acid until hemoptysis diminished in the following days. It was assumed that the risk of life-threatening rebleeding was high, so bronchial arterial embolization was performed. The arteriography detected the presence of a fistula connecting right bronchial and pulmonary arteries and it was occluded with bead-block particles of 500–600 μm. The subsequent control demonstrated flow extinction, the fistula was completely blocked (Fig. 1B). A week later, in the absence of hemoptysis, the patient was discharged.

Arterial malformations are commonly found in angiography conducted in hemoptysis.<sup>1</sup> Cases of systemic-pulmonary circulation shunts have been reported within parenchymal lung involvement, mostly due to bronchiectasis<sup>2</sup> or tuberculosis sequelae,<sup>3</sup> and rarely due to hereditary haemorrhagic telangiectasia.<sup>4</sup> We present an elderly woman with a congenital bronchial-pulmonary artery fistula and life-threatening hemoptysis, who was embolized with immediate successful angiographic result. Embolization is seen as a safe and effective treatment for life-threatening hemoptysis, recurrence rates depend on different etiologies.<sup>1</sup> Our patient has a considerable risk of rebleeding, that may lead to repeat embolization or elective surgery in the future.

## Conflicts of interest

The authors have no conflicts of interest to declare.

## Funding

There is no funding for this manuscript.



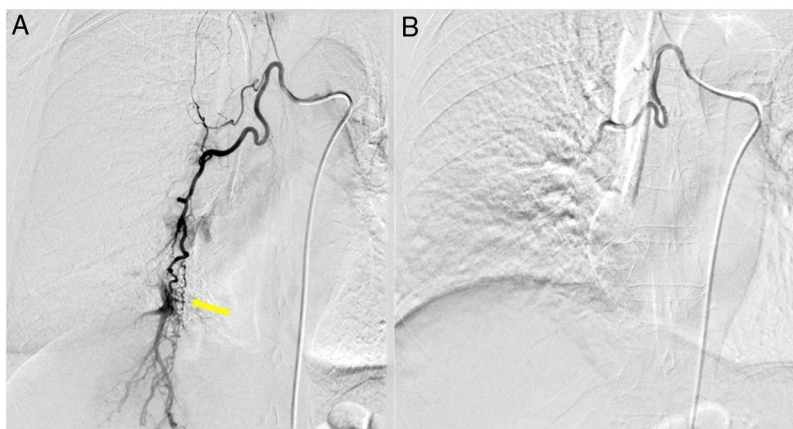

**Figure 1** Description. Angiography preprocedure (A) shows hypertrophy of right bronchial artery and the presence of a fistula between bronchial artery and pulmonary artery. Angiography postprocedure (B) shows the absence of flow to pulmonary artery.