

Poland syndrome and pneumothorax: the compelling evidence of an association



Dear Editor:

Poland Syndrome is a rare congenital deformity which mainly occurs sporadically but occasional familial cases have been reported.¹ It is characterized by unilateral absence of pectoralis muscle, typically in association with other deformities of the ipsilateral chest wall and/or upper limbs.¹ According to recent classifications, the pectoralis muscle anomaly alone is enough to establish diagnosis.² It predominantly affects the right hemithorax (67-75%), with rare bilateral cases described.⁽¹⁾ The most commonly accepted causal mechanism is related to disruption of blood supply through the subclavian artery during embryogenesis.³ Incidence varies from 1/70000 to 1/100000 live births, with a male to female ratio of 2-3 to 1.⁽¹⁾ Due to mild or even non-existent functional impairment, the condition is thought to be under-reported and underdiagnosed. Surgical correction is recommended in cases of significant functional or aesthetic impairment.⁴

We report the case of a 19 year-old male, admitted to the emergency room presenting with left-sided chest pain 24 hours after onset. He had no other complaints and there was no precipitating event, such as, trauma or infection. The patient was a non-smoker; with no relevant personal or family past medical history.

Physical examination showed the patient to be tachycardic and slightly polypneic. Thoracic inspection showed hypoplasia of the left thoracic wall due to the underdevelopment of the left pectoralis muscle and decreased chest expansion. No other structural abnormalities were observed on the affected side of the torso.

Also on the left hemithorax, there was hyperresonance to percussion and absent breath sounds on auscultation.

Chest x-ray showed a large left lung pneumothorax; a chest tube was successfully placed with clinical improvement and total lung expansion. Thoracic computer tomography (Figures 1 and 2) revealed hypoplasia of the major pectoralis muscle confirming the diagnosis of Poland Syndrome and ruled out other abnormalities. There was full resolution of the pneumothorax and the chest tube was removed after four days.



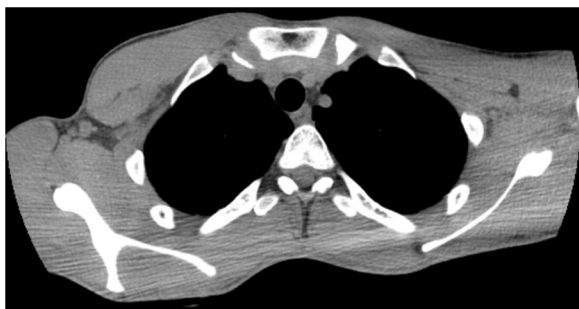

Figure 1 Thorax CT – showing left pectoralis muscle atrophy.



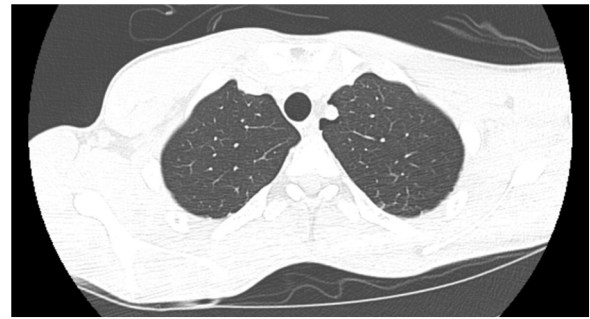

Figure 2 Thorax CT – showing left pectoralis muscle atrophy.

The definition of Poland Syndrome includes variable musculoskeletal deformities in multiple musculoskeletal structures, typically ipsilateral to the pectoralis major muscle hypoplasia.¹ As it is a rare, heterogeneous condition, the documentation of clinical cases and case series is of particular relevance for better understanding of its causes and physiopathology.

The case here presented of Poland syndrome and pneumothorax reinforces the hypothesis of an association between the two clinical entities. We carried out a systematic review on Pubmed and Embase databases; the results are summarised in Table 1. We identified five cases, all male patients, aged between 16 and 27 years. As well as the case described, there was one other which presented with a left-sided deformity, and three isolated pectoralis major muscle anomalies. Only in one case was the pneumothorax contralateral to the muscle hypoplasia; in four patients parenchymal bullae were found. The prevailing theory about the pathophysiology of this association refers to changes in the blood supply through the brachial arch during embryogenesis.^{3,5} Disruption at this level potentially affects the development of the lungs and pleura, increasing the risk of spontaneous primary pneumothorax. Cigarette smoking as an additional risk factor for pneumothorax should be considered, although no information about smoking habits has been included in previous case reports. Management approaches for primary spontaneous pneumothorax vary widely between institutions. The recommendations of the British Thoracic Society favour a conservative approach preferring aspiration to thoracostomy,⁶ however it is recognized that this approach is often ineffective and many medical institutions do not follow these recommendations.⁷ In the case described, a 24F chest tube was chosen based on availability and experience in our emergency services. The first episodes of cases 1 and 2,⁵ as well as case 3,⁸ were also managed by thoracostomy. The recurrent nature of cases 1 and 2⁵ and the existence of bullous parenchymal changes in cases 4 and 5⁹ led to a decision for surgical treatment. We can also draw attention to the fact that there are no specific recommendations for the treatment of pneumothorax in a patient with Poland Syndrome. There was a positive clinical outcome in all the cases reported, including this one.

This case supports the theory that the morphological alterations observed in Poland syndrome can extend to the pleural and pulmonary parenchyma and that there-

Table 1 Main characteristics of previous described cases associating Poland syndrome and pneumothorax. All patients were male.

Case number	Age	Hemi thorax*	Musculoskeletal anomalies [†]	Pneumothorax [‡]	Apical bullous alterations	Ref.
1	16	Left	None	Contralateral [°]	Bilateral	(5)
2	27	Right	Brachydactyly [§] of the ipsilateral hand	Ipsilateral [°]	Bilateral	(5)
3	22	Right	Ipsilateral superior micromelia [#] with shoulder and elbow joint mobility restriction	Ipsilateral	None	(8)
4	19	Right	None	Ipsilateral	Right	(9)
5	21	Right	None	Ipsilateral	Right	(9)

* Location of pectoralis muscle deformity; † Additional musculoskeletal deformities; ‡ Location in relation to the pectoralis muscle deformity; § Shortening of fingers; # Limb shortening; ° Recurrent pneumothorax.

for this population may benefit from greater clinical surveillance.

The possible hypothesized association between these two clinical entities is dependent on the reporting and analysis of more cases. Also, longitudinal epidemiological studies may be useful.

Disclosure

The authors report no financial support, off-label or investigational drug use.

Conflicts of interest

The authors have no conflict of interest to declare.

References

1. Fokin AA, Robicsek F. Poland's syndrome revisited. *Ann Thorac Surg.* 2002;74(6):2218–25.
2. Catena N, Divizia MT, Calevo MG, Baban A, Torre M, Ravazzolo R, et al. Hand and upper limb anomalies in Poland syndrome: a new proposal of classification. *J Pediatr Orthop.* 2012;32(7):727–31.
3. Bavinck JN, Weaver DD. Subclavian artery supply disruption sequence: hypothesis of a vascular etiology for Poland. Klippel-Feil, and Mobius anomalies. *Am J Med Genet.* 1986;23(4):903–18.
4. Urschel HC Jr. Poland's syndrome. *Chest Surg Clin N Am.* 2000;10(2):393–403, viii.
5. Luh SP, Yang PC, Lee CJ. Poland's syndrome with spontaneous pneumothorax: report of two cases. *J Formos Med Assoc.* 2002;101(2):148–51.

6. MacDuff A, Arnold A, Harvey J, Group BTSPDG. Management of spontaneous pneumothorax: British Thoracic Society Pleural Disease Guideline 2010. *Thorax.* 2010;65 Suppl 2:ii18–31.
7. Yoon J, Sivakumar P, O'Kane K, Ahmed L. A need to reconsider guidelines on management of primary spontaneous pneumothorax? *Int J Emerg Med.* 2017;10(1):9.
8. Celik B. [Poland's syndrome and spontaneous pneumothorax, a rare association]. *Tuberk Toraks.* 2010;58(2):173–6.
9. Tagarakis GI, Karangelis D, Tsantsaridou A, Tsolaki F, Daskalopoulos ME, Hevas A, et al. Poland's syndrome and recurrent pneumothorax: is there a connection? *J Cardiothorac Surg.* 2011;6:32.

Margarida Afonso^{a,*}, Tiago Alfaro^{a,b}, Jessica Cemlyn-Jones^{a,b}, Carlos Robalo Cordeiro^{a,b}

^a *Pneumology Unit A, Centro Hospitalar e Universitário de Coimbra, Coimbra, Portugal*

^b *Centre of Pneumology, Faculty of Medicine of the University of Coimbra, Coimbra, Portugal*

* Corresponding author. Margarida Afonso; Pneumology Unit A, Centro Hospitalar e Universitário de Coimbra, Praceta Prof. Mota Pinto, 3000-075 Coimbra, Portugal; Tel.: +30 400 400.

E-mail address: margaridaiafonso@gmail.com (M. Afonso).

<https://doi.org/10.1016/j.pulmoe.2018.07.005>
2531-0437/

© 2018 Sociedade Portuguesa de Pneumologia. Published by Elsevier España, S.L.U. This is an open access article under the CC BY-NC-ND license (<http://creativecommons.org/licenses/by-nc-nd/4.0/>).

Late biliobronchial fistula



Biliobronchial fistula (BBF) is a rare condition characterized by communication between the bile duct and the bronchial tree.¹ The first case was described by Peacock's in 1850 in a 20-year-old woman with hepatic echinococcosis.² Diagnosis

is mainly clinical, with radiological or endoscopic support,³ and therapeutic options range from conservative to invasive with highly variable results.⁴ We present the case of a patient admitted to our service with this unusual disorder.

An 88-year-old male was hospitalized with fever, shortness of breath and increased expectoration in the previous month. Fourteen years earlier he had had a partial hepatectomy for a biliary fistula secondary to the removal of a hydatid cyst, with elevation of the right hemidiaphragm as a result of the surgery, and residual lesions to the ipsilateral lung base. He was diagnosed with bronchiectasis with

Abbreviations: BBF, bronchobiliary fistula; CT, computerized tomography.