

revista portuguesa de PNEUMOLOGIA portuguese journal of pulmonology



www.revportpneumol.org

LETTERS TO THE EDITOR

Thoracic paraganglioma diagnosed in a patient with pulmonary tuberculosis – Case report



Paraganglioma torácico diagnosticado num paciente com tuberculose pulmonar – descrição de caso clínico

Dear Editor,

Paragangliomas are rare tumors with an incidence of 0.3-0.95% of neuroendocrine tumors, which arise from

specialized neural crest cells associated with autonomic ganglia (paraganglia) 1. Nearly 90% of these tumors arise from the medulla of the adrenal gland and are called "pheochromocytomas". When they have an extra-adrenal origin, they are termed "paragangliomas". Intrathoracic location is infrequent, corresponding only to 10% of paraganglioma cases.¹

Herein the authors described the case of a 50-yearold male patient, Caucasian, smoker. As a background he had arterial hypertension and discoid lupus erythematosus. His usual medication was candesartan 16 mg, deflazacort 3 mg/day and chloroquine 250 mg/day. He presented in our hospital complaining of dyspnea, cough, asthenia and weight loss with three weeks evolution. His physical exam was

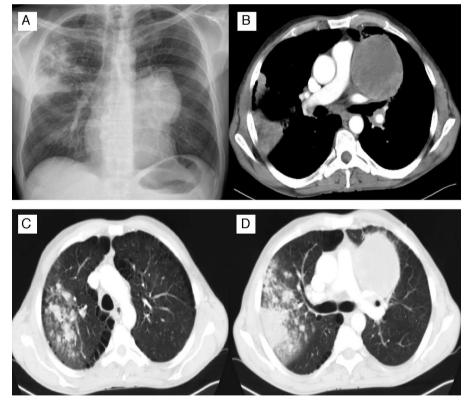

Figure 1 (A) Chest radiography: heterogeneous infiltration in the right upper lobe and homogeneous opacity in the left hilar region. (B)–(D) Chest Computed Tomography of the thorax: hypodense mass of 9 cm with well defined margins located in the mediastinum with extension to the left upper lobe, areas of consolidation in the right upper lobe associated with micro-nodular infiltration and ground-glass opacities.

 $2173-5115/ \\ \text{@ 2014 Sociedade Portuguesa de Pneumologia. Published by Elsevier España, S.L.U. All rights reserved.}$

280 LETTERS TO THE EDITOR

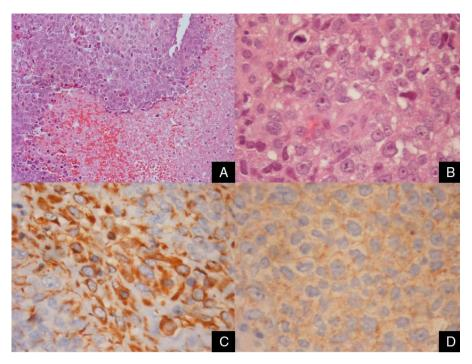

Figure 2 Surgical lung biopsy. A solid and poorly differentiated malignant neoplasm with extensive areas of necrosis (A – HE $200 \times$). The tumor cells had abundant eosinophilic cytoplasm and round nuclei with evident nucleoli (B – HE $600 \times$). Immunohistochemically, the neoplastic cells focally expressed vimentin (C – $600 \times$) and synaptophysin (D – $600 \times$) in the absence of epithelial and other markers (AE1/AE3, CK8/18, CK7, CK20, CK5, 34 β 12, EMA,TTF1, napsin-A, p63, calretinin, pS100, CD31, CD34, PLAP, beta-HCG, CD45, CD20, CD10, inhibin, C-kit, CD99, actin, desmin, GFAP, CD30, CD21, HMB45, CD56, CD23, alpha-fetoprotein, myeloperoxidase, lysozyme, WT1, ALK, HepPar-1). With those morphological and immunohistochemical characteristics in the appropriate clinical context, the diagnostic hypothesis of paraganglioma/pheochromocytoma was suggested.

unremarkable, except for malar and cervical cutaneous rash related to his discoid lupus. Chest X-ray and computed tomography showed pulmonary infiltrations in the right upper lobe and a mediastinic mass of 9cm (Fig. 1). Abdominal CT did not show any abnormalities. Sputum analysis confirmed a diagnosis of pulmonary tuberculosis and the patient started anti-tuberculosis treatment. His HIV and hepatitis virus status were negative. Bronchoalveolar samples were negative for malignancy and CT-guided transthoracic core biopsy of the mediastinal mass only showed necrotic tissue, so the patient underwent a surgical lung biopsy.

Despite treatment, clinical evolution was not favorable, with persistent fever, one episode of auricular flutter and hemodynamic instability. Antibacillary susceptibility testing revealed resistance to all first class drugs. At the 45th day of admission, patient developed an acute pulmonary edema with no response to medical treatment and he eventually died. Description of the surgical biopsy was only available post-mortem and suggested the diagnosis of a pheochromocytoma/paraganglioma – Fig. 2.

This clinical case illustrates a patient with concomitant diagnosis of pulmonary tuberculosis and a thoracic paraganglioma. Because the results of surgical biopsy were only known post-mortem, additional research on the evaluation of the diagnosis of paraganglioma, including determination of catecholamine and metanephrine levels, presence of distant metastasis and genetic testing were not possible.

Because this is a rare tumor, most of the literature describes only single case reports.^{2,3} In 2008, Mayo Clinic reported their experience with fourteen cases of treated mediastinal paragangliomas.⁴ Concomitant occurrence of tuberculosis and thoracic paraganglioma is even rarer, with very few previous reports⁵, making the diagnosis and treatment of these cases difficult and challenging.

In conclusion, paragangliomas are not usually suspected in the initial evaluation of a mediastinal mass because of its rarity, but it should be part of the differential diagnosis. The concomitant occurrence of tuberculosis may pose a diagnostic challenge in this case, leading to a delay in the diagnosis of this type of tumors.

Ethical considerations

Protection of people and animals. The authors declare that no experiments were performed on humans or animals for this study.

Confidentiality of data. The authors declare that they have followed the protocols of their work center on the publication of patient data.

Right to privacy and informed consent. The authors declare that no patient data appear in this publication.

LETTERS TO THE EDITOR 281

Conflict of interest

The authors declare that they have no conflicts of interest to the contents of the manuscript.

References

- Sandur S, Dasgupta A, Shapiro LJ, Arroliga AC, Mehta AC. Thoracic involvement with pheochromocytoma. A review. Chest. 1999;115:511–21.
- Lee JH, Lee SS, Lee JC, Kim MS, Choi JH. Functional mediastinal pheochromocytoma. Korean J Thorac Cardiovasc Surg. 2013;46:88-91.
- Liu L, Mei J, Che G. Asymptomatic paraganglioma of the posterior mediastinum misdiagnosed until operation. Thorac Cardiovasc Surg. 2010;58:302-4.
- Brown ML, Zayas GE, Abel MD, Young Jr WF, Schaff HV. Mediastinal paragangliomas: the mayo clinic experience. Ann Thorac Surg. 2008;86:946-51.

5. Roth GM, Kvale WF. Evaluation of pharmacologic tests as an aid in diagnosis of pheochromocytoma: with report of a case of pheochromocytoma and tuberculosis. Dis Chest. 1957;32:295–304.

J.F. Cruz a,* , L. Iglésias a , M. Monteiro b , M.J. Santos c , T. Pimentel b , R.P. Silva d

- ^a Serviço de Pneumologia, Hospital de Braga, Portugal
- b Serviço de Medicina Interna, Hospital de Braga, Portugal
 c Serviço de Endocrinologia, Hospital de Braga,
 Portugal
- ^d Serviço de Anatomia Patológica, Hospital de São João, Porto, Portugal

Corresponding author.

E-mail address: joaoffcruz@gmail.com (J.F. Cruz).

Ethical limits for noninvasive ventilation prescription



Limites éticos para a prescrição de ventilação não invasiva

To the Editor:

Non-Invasive Ventilation (NIV) is the treatment of choice in acute respiratory failure (ARF) related to Chronic Obstructive Pulmonary Disease exacerbation and Acute Cardiogenic Pulmonary Edema. 1,2 It has also demonstrated good results in a set of other consensual and systematized pathologies. 1,2 In addition NIV has been used as an alternative for ARF patients who have "'do-not-intubate" orders either due to poor prognosis associated with multiple comorbidities or terminal disease, or as palliative management of dyspnea. 2

Aiming to encourage discussion around this theme, the authors reviewed 508 medical records of patients undergoing NIV between November 2011 and May 2013, in *Hospital Geral do Centro Hospitalar e Universitário de Coimbra*, and identified 15 cases in which the use of NIV was the subject of ethical considerations: 6 patients with advanced cancer disease, 5 with multiple organ dysfunction, 3 with extensive stroke damage, and one patient with respiratory failure (RF)

Table 1	Arteria	l Blood Gas	(ABG) parameters evo	lution.
Paramete	ers	Baseline	After NIV trial	P value

Parameters	Baseline	After NIV trial	P value			
pH	7.31 ± 0.18	$\textbf{7.36} \pm \textbf{0.11}$	0.600			
PaCO ₂ (mmHg)	58.3 ± 25.0	51.9 ± 12.7	0.507			
PaO ₂ /FiO ₂	$\textbf{187.9} \pm \textbf{60.2}$	192.25 ± 67.2	0.882			
NIV, non-invasive ventilation.						

of central origin. The patients, 4 male and 11 females, had an average age of 65 ± 15 , and had an average age-adjusted Charlson comorbidity index of 6.5 ± 3.1 . Five patients presented type 1 RF, and 9 had type 2 RF. NIV was administered to one patient despite a lack of RF criteria. The average PaO_2/FiO_2 ratio was 187.9 ± 60.2 , and average $PaCO_2$ was 58.3 ± 25.0 mmHg. Seven patients presented acidosis (average PH: 7.19 ± 0.13): mixed in 4 cases, respiratory in 2, and metabolic in one patient. The application of pressure support ventilation of $11.4\pm2.8\,\text{cmH}_2\text{O}$, with $50.4\pm21.7\%\,\text{FiO}_2$ led to improved pH, PaO_2/FiO_2 and $PaCO_2$ but showed no statistical significance (Table 1). After 3.0 ± 4.2 days of NIV 13 of the 15 patients died. None of the 10 patients capable of assessing the efficacy subjectively referred relief of dyspnea.

In conclusion, we do not consider it appropriate to use NIV in situations where there is no legitimate justification. On the contrary: it is an inefficient and costly approach and often leads to misperceptions about end of life management.³ With our limited public health resources providing differentiated treatments to those who do not benefit from them could be considered ethically reprehensible because, as a consequence, treatment may not then be available for those who would benefit. NIV can on occasions contribute to a patient' comfort, when combined with other measures (like administration of morphine) in the appropriate institutions, but not in hospital emergency room.

References

- Elliot M, Nava S, Schonhofer B. Non-invasive ventilation & weaning, principles and practice. London: Hodder Arnold ND Hachette UK Company; 2010. p. 71–7.
- Fernandes L. Indicações e limites da VNI. In: Moita J, Santos C, editors. Manual de Ventilação Mecânica Não Invasiva. Lisboa: Publicações Ciência e Vida; 2012. p. 16–23.